The role of Spread through Air Spaces (STAS) in lung adenocarcinoma prognosis and therapeutic decision making

Maria I. Toki, Kevin Harrington, Konstantinos N. Syrigos

Short title: STAS in lung adenocarcinoma

Keywords: NSCLC, lung cancer, STAS, Adenocarcinoma

Abbreviations: STAS: Spread through air spaces, WHO: World Health Organization, ADC: Adenocarcinoma, IASLC: International Association for the Study of Lung Cancer, HR: Hazard Ratio, OS: Overall Survival, DFS: Disease-free survival, NSCLC: Non-Small Cell Lung Cancer, GGO: Ground-glass opacity, RFS: Recurrence-free survival, EGFR: Epidermal Growth Factor Receptor, ALK: Anaplastic lymphoma kinase, MTA1: Metastasis-associated protein 1, MUC21: Mucin-21, CT: Computed tomography, STAKS: Spread Through A Knife Surface

Acknowledgements: None.

Funding: This research did not receive any specific grant from funding agencies in the public, commercial, or not-for-profit sectors.

Conflict of Interest: All authors have no conflict of interest to report.

Number of pages: 19

Number of figures: 1

Number of tables: 1

Abstract

Spread through air spaces (STAS) was included as a novel pattern of invasion in lung adenocarcinoma by the World Health Organization in 2015. Since then, multiple studies have investigated the association of STAS with clinicopathological and molecular features and its implication in the prognosis of early stage lung cancer patients undergoing different surgery types. The aim of this comprehensive review is to present current data on the role of STAS and its perspective in lung adenocarcinoma management.

Introduction

Lung cancer is the most common malignancy with the highest mortality worldwide¹. Until recently, the patterns of cancer progression were via vascular, lymphatic, or transcoelomic spread. In 2015, the World Health Organization (WHO) classification of lung cancer included the concept of Spread Through Air Spaces (STAS) as a new pattern of invasion in lung adenocarcinoma (ADC)². Since then, STAS has been described in multiple histologic types apart from ADC and it has been the subject of extensive research regarding its value in therapeutic decision making.

STAS as an invasion pattern in lung cancer

In the WHO classification, STAS is defined as one or more pathologic micropapillary clusters, solid nests or single cells beyond the edge of the tumor into air spaces in the surrounding lung parenchyma, and separation from the main tumor other than tumor islands. Although the term aerogenous spread was used long before STAS, its role was unclear. In 2002, micropapillary component, already described in ovarian, breast and urinary bladder cancer, was also reported in lung ADC, as a histological component likely to metastasize and carry an unfavorable prognosis³. After its clinical value was becoming clearer, in the 2011 classification of ADC by International Association for the Study of Lung Cancer (IASLC), American Thoracic Society and European Respiratory Society, micropapillary pattern was recognized as

one of the 5 major growth patterns (lepidic, papillary, acinar, micropapillary and solid) and was included as a new histologic subtype with poor prognosis⁴. Onozato et al^{5, 6} used the term "tumor island" for isolated, large collections of tumor cells within alveolar spaces without well-demarcated micropapillary configuration. In this study although the authors observed that tumor islands were still interconnected with each other and with the main tumor by 3D-reconstruction, the prognosis was worse in ADC with this pathologic finding.

The concept of STAS and its prognostic value was first validated by Kodota et al⁷ in a retrospective cohort of 411 small (<2cm) resected stage I ADC. STAS was significantly correlated to distant and locoregional recurrence in the limited resection group, while there was no association with recurrence in the lobectomy group. In multivariate analysis, the presence of tumor STAS was an independent and the only risk factor of any recurrence in the limited resection group (HR: 3.08, p=0.014). In a study presented in the same year by Warth et al⁸, STAS was again associated with significantly reduced overall survival (OS) (p=0.02) and disease-free survival (DFS) (p=0.004), although in the multivariate analysis its unfavourable prognostic value was stage dependent. Notably, only a minority of the included patients underwent limited resection (1.9% wedge resection and 1.2% segmentectomy), and therefore subgroup analysis comparing recurrence rates was not performed.

Those two studies set the groundwork to establish criteria to distinguish STAS from artifacts. According to Kadota et al⁷, tumor floaters could be identified by the presence of clusters of cells randomly scattered over tissue and at the edges of the tissue section. Jagged edges of tumor cell clusters or linear strips suggested tumor fragmentation. Tumor cells distant from the main tumor were regarded as an artifact unless intraalveolar tumor cells could be demonstrated in a continuum of airspaces containing intraalveolar tumor cells back to the tumor edge. Warth et al⁸ scored tumor cells as STAS when there was no direct connection of the cells to the main tumor mass, they were arranged in loose small groups, and the distribution was consistent with the overall configuration of the circumferential tumor edge.

STAS association with clinical characteristics

STAS incidence ranges from 14.8 to 58.4% in Non-Small Cell Lung Cancer (NSCLC) ADC⁷⁻¹⁵. This frequency discordance can be attributed to pre-analytical variables and interpretation by pathologists. STAS classification also differs among studies, by the use of the distance from main tumor, the number of intervening alveoli or morphological features. The distance between ADC tumor surface and STAS is reported between 0.2 and 8.5 mm measured by ruler and 1 to 58 alveolar spaces^{7, 13}. Warth et al⁸ categorized STAS according to its distance from the primary lesion as limited if solid cell nests were no more than 3 alveoli away from primary tumor and extensive if it was more than 3 alveoli away. In other studies^{10, 12}, STAS was categorized as low (1-4 single cells or clusters) and high (>5 single cells or cell clusters) with the prognostic value of STAS being correlated with the grade while, Lee et al¹⁴ used morphology to classify tumor STAS into four patters.

STAS is related to specific growth patterns of ADC and is found in invasive histologic patterns, while its presence is an exclusion criterion for in situ and minimally invasive ADC^{2, 13, 16}. Early studies^{7, 8} showed that STAS was rare in lepidic-predominant ADC, while there was a strong correlation with high-grade histological patterns. Similarly, in subsequent studies^{14, 17, 18} STAS was associated with the absence of lepidic component and the presence of micropapillary, solid and cribriform predominant types, although cribriform is not an official subtype of the WHO classification². The association of STAS with cribriform component was further supported by a study by Ding et al¹⁹ in which 71.6% of tumors with a cribriform component were STAS positive.

STAS is generally associated with aggressive tumor characteristics like high tumor stage, nodal-positivity with distant metastasis, lymphovascular and pleural invasion, males, smoking history and higher carcinoembryonic antigen value^{7-10, 13, 14, 17}, while there is no correlation between STAS and age or surgery type²⁰. However some studies^{10, 14} have not confirmed an association of sex and smoking status with STAS. Current studies that are focusing on STAS correlations with clinicopathological features in lung ADC are shown in **Table 1**.

Prognostic significance of STAS in lung ADC

Surgical resection in patients with early-stage NSCLC, provides high cure rates, although the 5-year post-operative DFS is only 55.1% in pathological stage I patients²¹. Although lobectomy is the preferred procedure over limited resection for early stage NSCLC with a proven benefit²², the use of sublobar resection is still considered for small, non-invasive or minimally invasive lesions, especially those with ground-glass opacity (GGO) characteristics²³ and is increasing²⁴ although no definitive criteria exist to select candidates for limited resection. Based on current knowledge, the shorter survival could be explained by the presence of STAS.

As it was becoming clear that STAS may be a crucial risk factor of recurrence in stage I ADC treated with limited resection, more studies focused on its prognostic value in different surgery types. Dai et al¹³ found that STAS was an independent prognostic factor for poor recurrence free survival (RFS) (HR=1.66, p=0.043) and OS (HR=2.10, p=0.009) and that patients with stage IA ADC and STAS positivity had a similar prognosis to those with stage IB ADC. Subgroup analysis showed that tumor STAS affected survival in ADCs larger than 2 to 3 cm, while among patients with ADCs <2 cm, STAS failed to significantly stratify the prognosis. In this study, although 95% of patients underwent lobectomy, the prognostic impact of STAS was still evident. As adjuvant chemotherapy has been proven to benefit stage IB lung ADC with solid/micropapillary patterns²⁵, this finding raises the question whether STAS should be considered a staging factor similar to pleural invasion.

Shiono et al²⁶ reported that patients with STAS undergoing sublobar resection had a higher rate of pulmonary metastases than patients with STAS that underwent a lobectomy (25.8% vs 8.2%). STAS was a significantly worse prognostic factor for the sublobar resection group but not the lobectomy group. Another study²⁷ showed that the risk of local recurrence in limited resection was significantly associated with STAS (HR: 12.24, p=0.001) and tumor margins less than 1 cm (HR: 6.36, p=0.02). Interestingly, in patients with a resection margin greater than 2 cm, no local recurrence was observed regardless of the surgical operation or the presence of tumor STAS. To take a step further, Eguchi et al²⁸ investigated 1497 T1 patients who underwent lobectomy or sublobar invasion and found that sublobar resection was significantly associated with recurrence (HR=2.84, p<0.001) and lung cancer-specific

death (HR=2.63 p=0.021) in patients with STAS but not in those without STAS. Additionally, patients with STAS who underwent sublobar resection had a higher risk of locoregional recurrence regardless of margin-to-tumor ratio, while in patients without STAS locoregional recurrence was associated only with margin-to-tumor ratio less than 1. Similar results were demonstrated in an independent cohort by Kadota et al²⁹.

An important finding reported by Eguchi et al²⁸ was that pathologists were able to recognize STAS on intraoperative frozen sections with high sensitivity and specificity (71% and 92%, respectively). In previous reports, evaluation of STAS in frozen sections had unacceptably low sensitivity. In an early study³⁰, even the micropapillary pattern detection was suboptimal. Similarly, STAS evaluation in frozen sections from resected lung ADC had low sensitivity (50%) and negative predictive value (8%), as reported by Walts et al³¹.

Three recent meta-analyses further support STAS as a negative predictor of response and recurrence. Chen et al³² pooled data from 3754 patients from 14 studies and found that STAS was associated with inferior RFS (HR: 2.288) and OS (HR: 1.958) in lung ADC subgroup analysis. Similarly in a meta-analysis by Wang et al²⁰, STAS was an independent negative prognostic factor for progression free survival (PFS) (HR: 1.724) and OS (HR: 1.612), while Liu et al³³ included 12 studies with a total of 3564 patients of all histologic subtypes and showed that the presence of STAS predicted a worse outcome for 5-year RFS (HR: 1.84) and OS (HR: 1.78). Importantly, while in the lobectomy group there was a non-statistically significant trend towards shorter RFS in patients with STAS compared to patients without STAS, in the limited resection group STAS was a significant risk factor for recurrence (HR: 4.05). Other studies^{9, 10, 12, 14, 34} have also validated the invasive pattern of STAS as a significant prognostic marker in resected early stage NSCLC. In a study by Liu et al³⁵, the authors built a prognostic model for invasive lung ADC including STAS, visceral pleural invasion, vascular invasion and histological subtype, which could effectively predict recurrence and mortality.

STAS is an important pathological finding that in the future could even be considered as a factor in the staging system to guide therapeutic decisions. In clinical practice, if STAS can be accurately identified in frozen sections from limited resections,

a more extensive surgical approach or meticulous radiological follow-up could be considered. To this direction, an intraoperative specimen containing tumor and normal lung parenchyma could be acquired for review. Whether adjuvant treatment would benefit patients with stage IA tumors found positive for STAS is still unknown as prospective randomized trials are needed. Before this happens though, a universal pathological protocol about STAS evaluation is warranted.

Molecular alterations related to STAS

In terms of molecular alterations, reports have been conflicting. Several studies^{8, 9, 14, 36} have found that STAS positivity is associated with wild type EGFR and the presence of BRAF mutations, while others showed no association to EGFR¹⁰ or KRAS status^{8, 14}. STAS has also been found to be more common in tumors with ROS1 and ALK rearrangements^{14, 17, 37}.

So far there are no studies on the characterization of tumor microenvironment immune cell populations and their role in STAS pathogenesis. Neutrophils³⁸ might play a role in tumor shedding and aerogenous spread mainly through cell-to-cell contact rather than through soluble mediators. Regarding immune checkpoint expression, one study found no correlation between PD-L1 and STAS prevelance¹⁰.

The protein and signaling pathways responsible for STAS have not been elucidated yet. While STAS in Squamous Cell Carcinoma is associated with high mitotic rate and Ki-67 expression³⁹, no difference in proliferative activity in ADC has been found⁸. A positive association between metastasis-associated protein 1 (MTA1) and STAS in stage I to III resected NSCLC ADC has also been described⁴⁰. MTA1 is often overexpressed in the tumor microenvironment and has been associated with high metastatic rate and poor prognosis^{39, 41, 42}. Interestingly, MTA1 expression was associated with the growth pattern of ADC, while STAS presence was not. Another study that included tumors with ROS rearrangement showed frequent aerogenous spread with loss of E-cadherin³⁷. Before the inclusion of STAS as an invasion pattern, a study⁴³ investigated the role of major regulating molecules for cell attachment and found a correlation between laminin-5 and aerogenous spread as well as ligand

independent activation of EGFR pathway, probably conferring anoikis resistance. Aerogenous spread has also been correlated to ultrastructural changes of alveolar capillaries' endothelial cells, like active proliferation and regeneration⁴⁴. Tumor microenvironment interactions might also play a role in STAS through dysfunction of cell adhesions⁴⁵. In one case of lung ADC⁴⁶ consisting almost entirely of single cancer cell STAS, there was a high expression of mucin-21 (MUC21) by mRNA sequencing and immunohistochemistry (IHC). This was further confirmed by IHC analysis in an unselected series of 120 lung ADCs in which strong membranous expression of MUC21 correlated with incohesiveness.

STAS and preoperative imaging

STAS is a microscopic finding that implies a post-excision diagnosis by definition. As the presence of STAS in pathological specimens is a negative prognostic factor in early NSCLC treated with limited resection, pre-surgical stratification for STAS risk by radiological features could guide therapeutic decisions.

Although it was only recently recognized as an invasion mechanism, radiologists were active to investigate whether STAS positivity could be predicted by imaging criteria. A recent study even proposed a definition⁴⁷ based on computed tomography (CT) radiological features as: intrapulmonary discontinuous spread of neoplastic cells through airspaces and airways with discontinuous foci seen close to the primary tumor as satellite foci at distance including in the contralateral lung. Recent studies show that CT images may help identify the presence of STAS in lung ADC. CT features that suggest STAS are centrilobular nodules and branching opacities (tree-in-bud nodules) with poorly-defined margins and ground glass attenuation⁴⁷. STAS is also associated with spiculation, absence of air bronchogram, pleural retraction, and presence of notch^{15, 17}. Tumor diameter on CT, and specifically tumor diameter larger than 2 cm, has also been reported to be predictive of STAS ^{10, 15, 48}. Other studies show that the solid component of nodules^{9, 10, 17} is associated with positive STAS. Interestingly, Kim et al¹⁷ reported that the percentage of solid component (defined as maximum diameter of the solid component/maximum

diameter) of the lesion on CT but not tumor diameter was an independent predictor of STAS and a cut-off value of 90% had a high sensitivity and specificity (89.2% and 60.3% respectively).

A recent retrospective study⁴⁹ of 62 patients showed that STAS was mainly found in lesions appearing solid by CT and was associated with higher CT value in Hounsfield units (p = 0.011) but it was also present in 1/13 cases of GGO. Another study¹⁰ also reported STAS positivity in 10/36 cases of pure GGO by CT features, suggesting that GGO on imaging does not preclude presence of invasive patterns like STAS. Similarly, STAS positivity was significantly related to solid nodule on CT in a series of resected stage I ADC by thoracoscopic surgery¹⁸. In primary tumors evaluated by PET-CT higher maximum standardized uptake value has been associated with STAT presence^{9, 10}.

Even though pre-surgical risk stratification by STAS is a promising approach, there are inherent limitations. CT technical parameters, like CT scan section thickness or the use of enhanced scans can affect accurate characterization of nodules. Additionally, intra- and inter-reader variability affects reproducibility. As technology advances, the application of computer aided diagnostic approaches like deep learning (radiomics) of both nodular and peri-nodular features could be useful in identifying STAS radiological characteristics not perceived by human reader.

STAS as an artifact

There is still a lot of skepticism about the inclusion of STAS as an invasion pattern, arguing that it is not sufficiently studied or mature to be included into the WHO classification.

STAS has been criticized to be an artifact caused by disruption of tumor cells and spread along the alveolar spaces ex vivo attributed to lung specimen sectioning, a phenomenon known as "Spread Through A Knife Surface"⁵⁰ (STAKS) and mechanical forces. Extraneous tissue contamination in pathological specimens has been described as a potential cause of diagnostic error, especially if the misplaced fragments are from malignant tissue. This artifact may arise during tissue processing and slide preparation and its frequency ranges from 0.01% to 2.9%^{51, 52}. A STAS like phenomenon was recently described in three cases of diffuse idiopathic pulmonary neuroendocrine (NE) cell hyperplasia⁵³, in which freely-floating aggregates of hyperplastic NE cells were spilling over into air cavities and seen to emanate around foci of NE hyperplasia. The authors supported that displacement of NE cell-unaccompanied bronchial epithelium sheets and occurrence of erythrocytes in air spaces in close relationship with NE cells fragments point towards an artifactual origin upon mechanical fragmentation of lung tissue.

A prior prospective study by Blaauwgeers et al⁵⁴ showed that tumor islands or loose tumor cells were identified in 73% of cases (higher than the reported STAS incidence) and the majority could be attributed to mechanical artifacts related to surgical resection and gross room specimen processing. Benign loose fragments within alveolar spaces were also found in 61% of the cases. Interestingly, although the authors support that STAS can be attributed to mechanical forces caused by specimen handling, they did not demonstrate a different incidence of loose fragments in different procedure groups (Video assisted thoracoscopic surgery vs thoracotomy) and some loose tissue fragments were found in areas on the slide that were cut before passing through tumor tissue. In a case series Lu et al⁵⁵ also described two cases of extensive STAS predominant pattern that the main tumor was not cut either by the surgeon or pathologist providing further evidence that STAS is not a STAKS artifact.

Other hypotheses for STAS origin are poor or delayed tissue fixation and although exceedingly rare, tumor seeding after biopsy as it increases the risk of tumor cell dissemination^{56, 57}. Shiono et al⁹ in their study could not find differences in the rates of STAS between surgical procedures, between the patients who underwent initial lobectomy or segmentectomy, or those who underwent other procedures like biopsy. Similarly, several other studies did not find significant differences in STAS positivity among different surgical procedures (lobectomy vs limited resection)^{7, 13}, although thoracotomy and thoracoscopic surgery were not evaluated separately. However, in a recent study¹⁸ that included stage I ADC tumors resected by thoracoscopic surgery, the authors hypothesized that bigger specimen in lobectomy was more likely to present STAS than smaller specimen in sublobar resection. Although there was a higher incidence of STAS in the lobectomy group

compared to the limited resection group, the difference was not statistically significant in multivariate analysis.

Another issue for debate is the mechanism of development and survival of the floating tumor cells that constitute the STAS entity. Currently, there is lack of biological understanding of how STAS occurs. STAS by definition requires cell discohesiveness, detachment from the surrounding extracellular matrix and anchorage-independent survival. Although detachment of normal epithelial cells form basement membrane causes apoptosis (anoikis)^{58, 59}, anchorage-independent survival and growth especially of transformed cells has been previously described^{60, 61}. Specifically, micropapillary lung ADC loose cells show anchorage independent growth and resistance to apoptosis. In the study by Kamiya et al⁶², loss of vascularity and cell–matrix contact, as well as preservation of intercellular junctions in micropapillary tufts were demonstrated. More studies are needed to elucidate how tumor cells evade apoptosis and whether STAS is followed by re-attachment of tumor fragments to basement membrane.

It is still controversial if STAS is just a reproducible artifact and not associated to tumor invasion. Although there is a prognostic argument in favor of STAS, there is also criticism that STAS is only correlated with adverse prognostic factors such as high-grade histologic patterns, lymphovascular and visceral pleural invasion. However, in a meta-analysis by Chen et al³² the prognostic value of STAS remained significant in multivariate analysis when high-grade histologic patterns of ADCs and other risk predictors were included. Given the consistency of the findings in multiple independent studies and different histologic types, it seems unlikely STAS is an artifact. The distinction though between an artifact and STAS has significant clinical importance regarding adequacy of resection and risk of local recurrence. Pathologists need to be rigorous with the use of standardized tissue handling protocols of surgical material in order to avoid creation of artifacts with floating tumor cells or clusters. On the other hand, surgeons would have to provide adequate normal lung parenchyma to pathologist for accurate STAS evaluation.

More studies are required to clarify whether STAS has a role in staging and clinical management. Additionally, the criteria used to define STAS vary among studies. Based on current data, preoperative diagnosis of STAS could guide the

selection of surgical procedures. Patients with tumors <3cm should be examined for STAS to assess whether limited resection is a reasonable option, as it leads to higher risk of recurrence in patients with STAS. If the patient is eligible for limited resection, the surgeon needs to ensure sufficient surgical margins larger than 2 cm. A suggested therapeutic approach is presented in **Figure 1**.

Conclusion

In summary, STAS has been already identified in multiple histologic subtypes of lung cancer and is suggested to represent a poor prognostic factor for recurrence and survival. Its role in staging and therapeutic decisions is still unclear, but identification of this histologic finding by pathologists provides useful prognostic information. More studies are warranted to uniform pathological protocols for STAS definition and classification, as there is great discordance among studies. It is also important to find ways to minimize inter-observer variation and increase reproducibility and diagnostic agreement among pathologists. As most reports are coming from retrospective studies, more prospective clinical trials are necessary to define postoperative strategy and optimal treatment approach.

Table 1: STAS frequency and factors associated with STAS in lung ADC

Study	Year	Study population	Histologic type	% STAS	Clinicopathological factors	Histology	Mutations	Prognosis	Imaging features
Kadota et al ⁷	2015	411	ADC	38	Lymphovascular invasion	Micropapillar y and solid component	NR	个RR in limited resection group	NR
Warth et al ⁸	2015	569	ADC	50.6	Male, pathological stage, nodal positivity, distant metastasis	Invasive pattern	EGFR (-) BRAF (+) No association with KRAS	↓OS, ↓DFS (stage dependent)	NR
Shiono et al ⁹	2016	318	ADC	14.8	Lymphovascular and pleural invasion, male, smoking, stage IB, CEA	NR	EGFR (-)	↓OS, ↓RFS	Solid nodule, SUVmax
Dai et al ¹³	2017	544	ADC	30.3	Male	Invasive pattern	NR	↓OS, ↓RFS, IA with 2-3cm and STAS (+) similar prognosis to IB	NR
Uruga et al ¹²	2017	208	ADC	47.6	Lymphovascular and pleural inasion, tumor size >10mm	Solid predominant component	NR	↓RFS	NR
Lee et al ¹⁴	2017	316	ADC	50.6	Lymphovascular invation, pathological stage, nodal positivity	Invasive pattern	EGFR (-), ALK (+), ROS1 (+), No association to KRAS	↑RR, ↓RFS	NR
Masai et al ²⁷	2017	508	All	15	Lymphovascular and pleural invasion, male, smoking	Micropapillar y and solid component	NR	↑RR	NR
Toyokawa et al ¹⁰	2018	276	ADC	55.4	Pleural invasion, tumor size, CEA	Invasive pattern	No association to EGFR mutations	↓OS, ↓RFS	Tumor diameter, SUVmax, C/T ratio
Eguchi et al ²⁸	2018	1497	ADC	NR	NR	NR	NR	↑RR, ↓LCSD, ↓RFS (limited resection vs lobectomy)	NR
Toyokawa et al ¹⁵	2018	327	ADC	58.4	Tumor size, nodal positivity, pathological stage	NR	NR	NR	Presence of notch, absence of GGO, C/T ratio
Kim et al ¹⁷	2018	276	ADC	33.3	Lymphatic invasion, nodal positivity	Papillary, micropapillar y, solid, and cribriform component	EGFR (-), ALK (+)	NR	Solid nodule, tumor density, C/T ratio, central low attenuatio n, ill- defined opacity, no air bronchogr am, % of solid componen t

Song et al ¹⁸	2019	277	ADC	31	Lymphovascular and pleural invasion	Micropapillar y and solid component	NR	NR	Solid nodule
Ding et al ¹⁹	2019	208	ADC	51.4	Tumor size, nodal positivity	Micropapillar y, solid and cribriform component	NR	↓OS, ↓RFS	NR
Kadota et al ²⁹	2019	735	ADC	34	Lymphovascular invasion, male, nodal positivity, pathological stage	Micropapillar y, solid and cribriform component	ALK (+)	↓OS, ↓RFS (limited resection vs lobectomy)	NR

Abbreviations: STAS = Spread through air spaces, CT = Computed tomography, ADC = Adenocarcinoma, C/T ratio = Consolidation/tumor ratio, RFS = Recurrence free survival, OS = Overall survival, RR = Recurrence rate, SUVmax = maximum standardized uptake value, LCSD = Lung cancer specific death, EGFR = Epidermal Growth Factor Receptor, ALK = Anaplastic lymphoma kinase, NR = Not reported

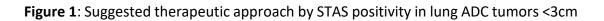

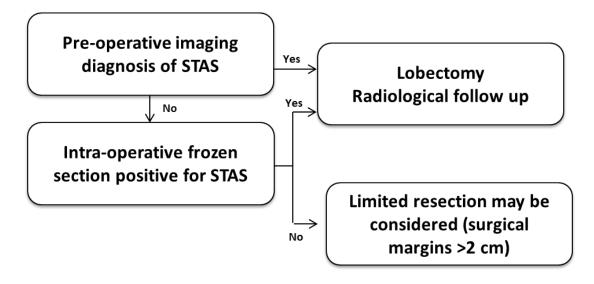

Abbreviations: STAS = Spread through air spaces

REFERENCES

1. Torre LA, Bray F, Siegel RL, Ferlay J, Lortet-Tieulent J, Jemal A. Global cancer statistics, 2012. *CA: A Cancer Journal for Clinicians* 2015;65:87-108.

2. Travis WD, et al. The 2015 World Health Organization Classification of Lung Tumors: Impact of Genetic, Clinical and Radiologic Advances Since the 2004 Classification. *Journal of Thoracic Oncology* 2015;10:1243-1260.

3. Amin MB, et al. Micropapillary Component in Lung Adenocarcinoma: A Distinctive Histologic Feature With Possible Prognostic Significance. *The American Journal of Surgical Pathology* 2002;26:358-364.

4. Travis WD, et al. International association for the study of lung cancer/american thoracic society/european respiratory society international multidisciplinary classification of lung adenocarcinoma. *Journal of thoracic oncology : official publication of the International Association for the Study of Lung Cancer* 2011;6:244-285.

5. Onozato ML, et al. Tumor Islands in Resected Early-stage Lung Adenocarcinomas are Associated With Unique Clinicopathologic and Molecular Characteristics and Worse Prognosis. *The American Journal of Surgical Pathology* 2013;37:287-294.

6. Onozato ML, Klepeis VE, Yagi Y, Mino-Kenudson M. A role of three-dimensional (3D) reconstruction in the classification of lung adenocarcinoma. *Stud Health Technol Inform* 2012;179:250-256.

7. Kadota K, et al. Tumor Spread through Air Spaces is an Important Pattern of Invasion and Impacts the Frequency and Location of Recurrences after Limited Resection for Small Stage I Lung Adenocarcinomas. *Journal of Thoracic Oncology* 2015;10:806-814.

8. Warth A, et al. Prognostic Impact of Intra-alveolar Tumor Spread in Pulmonary Adenocarcinoma. *The American Journal of Surgical Pathology* 2015;39:793-801.

9. Shiono S, Yanagawa N. Spread through air spaces is a predictive factor of recurrence and a prognostic factor in stage I lung adenocarcinoma⁺. *Interactive CardioVascular and Thoracic Surgery* 2016;23:567-572.

10. Toyokawa G, et al. Significance of Spread Through Air Spaces in Resected Pathological Stage I Lung Adenocarcinoma. *The Annals of Thoracic Surgery* 2018;105:1655-1663.

11. Kadota K, et al. Tumor Spread Through Air Spaces Is an Independent Predictor of Recurrence-free Survival in Patients With Resected Lung Squamous Cell Carcinoma. *The American Journal of Surgical Pathology* 2017;41:1077-1086.

12. Uruga H, Fujii T, Fujimori S, Kohno T, Kishi K. Semiquantitative Assessment of Tumor Spread through Air Spaces (STAS) in Early-Stage Lung Adenocarcinomas. *Journal of Thoracic Oncology* 2017;12:1046-1051.

13. Dai C, et al. Tumor Spread through Air Spaces Affects the Recurrence and Overall Survival in Patients with Lung Adenocarcinoma >2 to 3 cm. *Journal of Thoracic Oncology* 2017;12:1052-1060.

Lee JS, Kim EK, Kim M, Shim HS. Genetic and clinicopathologic characteristics of lung adenocarcinoma with tumor spread through air spaces. *Lung Cancer* 2018;123:121-126.
 Toyokawa G, et al. Computed tomography features of resected lung

adenocarcinomas with spread through air spaces. *The Journal of Thoracic and Cardiovascular Surgery* 2018;156:1670-1676.e1674.

16. Dai C, et al. Tumor spread through air spaces (STAS): a call for more evidence. *Journal of Thoracic Disease* 2017;9:E951-E953.

17. Kim SK, et al. Lung Adenocarcinoma: CT Features Associated with Spread through Air Spaces. *Radiology* 2018;289:831-840.

18. Song T, et al. Impacts of thoracoscopic surgery and high grade histologic subtypes on spread through air spaces in small stage I lung adenocarcinomas. *Journal of Cancer Research and Clinical Oncology* 2019;145:2375-2382.

19. Ding Q, et al. Characterization of lung adenocarcinoma with a cribriform component reveals its association with spread through air spaces and poor outcomes. *Lung Cancer* 2019;134:238-244.

20. Wang S, Hao J, Qian C, Wang H. Tumor Spread Through Air Spaces Is a Survival Predictor in Non-Small-Cell Lung Cancer. *Clin Lung Cancer* 2019;20:e584-e591.

21. Hung J-J, Jeng W-J, Hsu W-H, Chou T-Y, Huang B-S, Wu Y-C. Predictors of Death, Local Recurrence, and Distant Metastasis in Completely Resected Pathological Stage-I Non– Small-Cell Lung Cancer. *Journal of Thoracic Oncology* 2012;7:1115-1123.

22. Ginsberg RJ, Rubinstein LV. Randomized trial of lobectomy versus limited resection for T1 N0 non-small cell lung cancer. Lung Cancer Study Group. *Ann Thorac Surg* 1995;60:615-622; discussion 622-613.

23. Vansteenkiste J, et al. 2nd ESMO Consensus Conference on Lung Cancer: early-stage non-small-cell lung cancer consensus on diagnosis, treatment and follow-up. *Ann Oncol* 2014;25:1462-1474.

24. Varlotto JM, et al. Identification of Stage I Non-small Cell Lung Cancer Patients at High Risk for Local Recurrence Following Sublobar Resection. *Chest* 2013;143:1365-1377.

25. Qian F, et al. Prognostic significance and adjuvant chemotherapy survival benefits of a solid or micropapillary pattern in patients with resected stage IB lung adenocarcinoma. *J Thorac Cardiovasc Surg* 2018;155:1227-1235 e1222.

26. Shiono S, Endo M, Suzuki K, Yarimizu K, Hayasaka K, Yanagawa N. Spread Through Air Spaces Is a Prognostic Factor in Sublobar Resection of Non-Small Cell Lung Cancer. *The Annals of Thoracic Surgery* 2018;106:354-360.

27. Masai K, et al. Prognostic Impact of Margin Distance and Tumor Spread Through Air Spaces in Limited Resection for Primary Lung Cancer. *Journal of Thoracic Oncology* 2017;12:1788-1797.

28. Eguchi T, et al. Lobectomy Is Associated with Better Outcomes than Sublobar Resection in Spread through Air Spaces (STAS)-Positive T1 Lung Adenocarcinoma: A Propensity Score–Matched Analysis. *Journal of Thoracic Oncology* 2019;14:87-98.

29. Kadota K, et al. Limited Resection Is Associated With a Higher Risk of Locoregional Recurrence than Lobectomy in Stage I Lung Adenocarcinoma With Tumor Spread Through Air Spaces. *The American Journal of Surgical Pathology* 2019;43:1033-1041.

30. Yeh Y-C, et al. Using frozen section to identify histological patterns in stage I lung adenocarcinoma of \leq 3 cm: accuracy and interobserver agreement. *Histopathology* 2015;66:922-938.

31. Walts AE, Marchevsky AM. Current Evidence Does Not Warrant Frozen Section Evaluation for the Presence of Tumor Spread Through Alveolar Spaces. *Archives of Pathology* & Laboratory Medicine 2018;142:59-63.

32. Chen D, et al. Tumor Spread Through Air Spaces in Non-Small Cell Lung Cancer: A Systematic Review and Meta-Analysis. *Ann Thorac Surg* 2019;108:945-954.

33. Liu H, Yin Q, Yang G, Qie P. Prognostic Impact of Tumor Spread Through Air Spaces in Non-small Cell Lung Cancers: a Meta-Analysis Including 3564 Patients. *Pathol Oncol Res* 2019;25:1303-1310.

34. Morimoto J, et al. Impact of free tumor clusters on prognosis after resection of pulmonary adenocarcinoma. *The Journal of Thoracic and Cardiovascular Surgery* 2016;152:64-72.e61.

35. Liu A, et al. Predictive value of a prognostic model based on pathologic features in lung invasive adenocarcinoma. *Lung Cancer* 2019;131:14-22.

36. Hu S-Y, et al. Correlation of tumor spread through air spaces and clinicopathological characteristics in surgically resected lung adenocarcinomas. *Lung Cancer* 2018;126:189-193.

37. Jin Y, et al. Frequent aerogenous spread with decreased E-cadherin expression of ROS1-rearranged lung cancer predicts poor disease-free survival. *Lung Cancer* 2015;89:343-349.

38. Wislez M, et al. Neutrophils Promote Aerogenous Spread of Lung Adenocarcinoma with Bronchioloalveolar Carcinoma Features. *Clinical Cancer Research* 2007;13:3518-3527.

39. Lu S, et al. Spread through Air Spaces (STAS) Is an Independent Predictor of Recurrence and Lung Cancer–Specific Death in Squamous Cell Carcinoma. *Journal of Thoracic Oncology* 2017;12:223-234.

40. Liu Y, et al. Relationship between MTA1 and spread through air space and their joint influence on prognosis of patients with stage I-III lung adenocarcinoma. *Lung Cancer* 2018;124:211-218.

41. Li SH, et al. Overexpression of metastasis-associated protein 1 is significantly correlated with tumor angiogenesis and poor survival in patients with early-stage non-small cell lung cancer. *Ann Surg Oncol* 2011;18:2048-2056.

42. Zhou N, et al. MTA1-upregulated EpCAM is associated with metastatic behaviors and poor prognosis in lung cancer. *J Exp Clin Cancer Res* 2015;34:157.

43. Kodama K, et al. Laminin 5 expression protects against anoikis at aerogenous spread and lepidic growth of human lung adenocarcinoma. *International Journal of Cancer* 2005;116:876-884.

44. Jin E, et al. Aerogenous spread of primary lung adenocarcinoma induces ultrastructural remodeling of the alveolar capillary endothelium. *Human Pathology* 2001;32:1050-1058.

45. Kuner R, et al. Global gene expression analysis reveals specific patterns of cell junctions in non-small cell lung cancer subtypes. *Lung Cancer* 2009;63:32-38.

46. Yoshimoto T, et al. Mucin 21 is a key molecule involved in the incohesive growth pattern in lung adenocarcinoma. *Cancer Sci* 2019;110:3006-3011.

47. Gaikwad A, et al. Aerogenous Metastases: A Potential Game Changer in the Diagnosis and Management of Primary Lung Adenocarcinoma. *American Journal of Roentgenology* 2014;203:W570-W582.

48. de Margerie-Mellon C, Onken A, Heidinger BH, VanderLaan PA, Bankier AA. CT Manifestations of Tumor Spread Through Airspaces in Pulmonary Adenocarcinomas Presenting as Subsolid Nodules. *J Thorac Imaging* 2018;33:402-408.

49. Koezuka S, et al. Toward improving prognosis prediction in patients undergoing small lung adenocarcinoma resection: Radiological and pathological assessment of diversity and intratumor heterogeneity. *Lung Cancer* 2019;135:40-46.

50. Thunnissen E, Blaauwgeers HJLG, Cuba EMVd, Yick CY, Flieder DB. Ex Vivo Artifacts and Histopathologic Pitfalls in the Lung. *Archives of Pathology & Laboratory Medicine* 2016;140:212-220.

51. Layfield LJ, Witt BL, Metzger KG, Anderson GM. Extraneous Tissue: A Potential Source for Diagnostic Error in Surgical Pathology. *American Journal of Clinical Pathology* 2011;136:767-772.

52. Gephardt GN, Zarbo RJ. Extraneous tissue in surgical pathology: a College of American Pathologists Q-Probes study of 275 laboratories. *Arch Pathol Lab Med* 1996;120:1009-1014.

53. Pelosi G, et al. Spread of hyperplastic pulmonary neuroendocrine cells into air spaces (S.H.I.P.M.E.N.T.S): A proof for artifact. *Lung Cancer* 2019;137:43-47.

54. Blaauwgeers H, et al. A Prospective Study of Loose Tissue Fragments in Non–Small Cell Lung Cancer Resection Specimens: An Alternative View to "Spread Through Air Spaces". *The American Journal of Surgical Pathology* 2017;41:1226-1230. 55. Lu S, Rekhtman N, Eguchi T, Jones D, Adusumilli P, Travis W. P3.01-029 Cases Demonstrating Spread Through Air Spaces (STAS) Reflects Invasive Growth and Not an Artifact: Topic: Morphology. *Journal of Thoracic Oncology* 2017;12:S1137.

56. Matsuguma H, Nakahara R, Kondo T, Kamiyama Y, Mori K, Yokoi K. Risk of Pleural Recurrence After Needle Biopsy in Patients With Resected Early Stage Lung Cancer. *The Annals of Thoracic Surgery* 2005;80:2026-2031.

57. Blaauwgeers H, Russell PA, Jones KD, Radonic T, Thunnissen E. Pulmonary loose tumor tissue fragments and spread through air spaces (STAS): Invasive pattern or artifact? A critical review. *Lung Cancer* 2018;123:107-111.

58. Frisch S, Francis H. Disruption of epithelial cell-matrix interactions induces apoptosis. *The Journal of Cell Biology* 1994;124:619-626.

59. Frisch SM, Ruoslahti E. Integrins and anoikis. *Current Opinion in Cell Biology* 1997;9:701-706.

60. Zugasti O, et al. Raf-MEK-Erk Cascade in Anoikis Is Controlled by Rac1 and Cdc42 via Akt. *Molecular and Cellular Biology* 2001;21:6706-6717.

61. Khwaja A, Rodriguez-Viciana P, Wennström S, Warne PH, Downward J. Matrix adhesion and Ras transformation both activate a phosphoinositide 3-OH kinase and protein kinase B/Akt cellular survival pathway. *The EMBO Journal* 1997;16:2783-2793.

62. Kamiya K, et al. Histopathological features and prognostic significance of the micropapillary pattern in lung adenocarcinoma. *Modern Pathology* 2008;21:992-1001.