

doi: 10.1093/jscr/rjx002 Case Report

CASE REPORT

# Follicular thyroid carcinoma presenting with pathological fracture of the humerus at initial diagnosis

Wanding Yang\*, WaiSum Cho, Sudip Das, and Peter Conboy

Department of Otorhinolaryngology, Head and Neck Surgery, Leicester Royal Infirmary, Infirmary Square, LE1 5WW, UK

\*Correspondence address. Department of Otorhinolaryngology, Head and Neck Surgery, Leicester Royal Infirmary, Infirmary Square, LE1 5WW, UK. Tel: +07894431802; Fax: +44 1162586082; E-mail: dingyang@doctors.org.uk

### **Abstract**

Differentiated carcinomas of the thyroid gland usually have a good prognosis with prognosis often discussed in terms of 20 year survival. Nevertheless its 10-year-survival rate decreases when accompanied by distant metastasis. Follicular thyroid cancer (FTC) is the second most common thyroid cancer and usually presents with a solitary thyroid nodule with or without cervical lymphadenopathy. Distance metastasis at initial diagnosis is seldom observed with incidence range from 1 to 9%. In cases of bone metastasis, the incidence is only 2–3% and weight-bearing skeleton is preferentially affected. In our case, we present a patient with FTC that metastasized to the upper limb causing severe pain and pathological fracture at the initial presentation.

### INTRODUCTION

Follicular carcinoma of thyroid gland is the second most common thyroid cancer after papillary thyroid carcinoma. Clinically, differentiated thyroid cancer (DTC) commonly presents with a solitary thyroid nodule and/or cervical lymphadenopathy. Distant metastasis at initial presentation, especially those involving bone, is seldom seen and associated with poor clinical outcomes. In those cases, the axial skeleton and in particular the spine and the ribs are preferentially involved resulting symptoms such as severe pain and compression fracture [1, 2]. A pathological fracture of the upper limb as an initial symptom of a late diagnosis of DTC is therefore extremely rare and has almost never been reported in literature. In this paper, we present a case of a patient with follicular thyroid cancer who presented with pathological fracture of the humerus without preceding illness.

### **CASE REPORT**

A previously fit and well 38-year-old man was presented to the emergency department with immediate extreme pain in the left arm after twisting it at home that day. Plain radiographs of the left upper limb showed a fracture of the left proximal humerus associated with a lytic lesion (Fig. 1).

An urgent staging magnetic resonance imaging (MRI) of the left humerus demonstrated a fairly well-defined destructive lesion of proximal left humerus, which measured ~6 cm cranio-caudally (Fig. 2). Both the cortex and the marrow were diffusely infiltrated and there was a small extra-osseous tumour mass anteriorly. Computed tomography (CT) scan of thorax/abdomen/pelvis with contrast could not identify a clear primary source of malignancy but it showed an enlarged right lobe thyroid gland with retrosternal extension (Fig. 3).

Received: October 28, 2016. Accepted: January 3, 2017

Published by Oxford University Press and JSCR Publishing Ltd. All rights reserved. © The Author 2017.

This is an Open Access article distributed under the terms of the Creative Commons Attribution Non-Commercial License (http://creativecommons.org/licenses/by-nc/4.0/), which permits non-commercial re-use, distribution, and reproduction in any medium, provided the original work is properly cited. For commercial re-use, please contact journals.permissions@oup.com

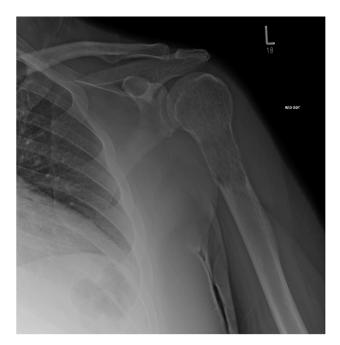

Figure 1: X-ray showed lytic lesion and pathological fracture of left proximal humerus. Plain radiographs of the left.

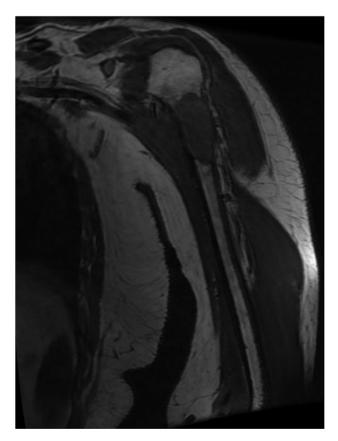

Figure 2: MRI left humerus showed pathological fracture of the neck and proximal shaft humerus, measure  $6 \times 2.5 \times 2.8 \, \text{cm}$  in maximal dimension. An urgent staging magnetic resonance.

The thyroid lobe was investigated 6 years before where a multi-nodular goitre (MNG) with a dominant solitary nodule on the right thyroid lobe was discovered. Ultrasound did not show

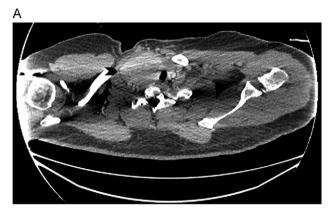

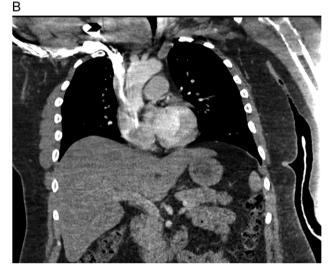

Figure 3: CT Chest with contrast showed an enlarged right lobe thyroid gland with retrosternal extension causing compression and deviation of trachea (arrow). (A) axial view. (B) coronal view. CT scan.

any suspicious characteristics. A fine needle aspiration cytology (FNAC) specimen of the solitary nodule was reported as a Thy2 with features consistent with a simple nodule. The investigations were arranged by the patient's general medical practitioner who reassured the patient without the input of secondary services.

Following the finding of the CT scan, the patient was referred to the local ENT department, where ultrasound of the neck and core biopsy of the thyroid nodule was conducted. The image confirmed a MNG with largest nodule in the right lobe. And the core biopsy showed a follicular pattern with thyroid follicles of varying sizes set in a mixture of fibrous tissue.

A CT guided biopsy of the left humerus after the initial presentation confirmed a metastatic thyroid cancer.

The patient underwent urgent excision of tumour and replacement of left proximal humerus. Histologically, the mass from the left proximal humerus demonstrated features consistent with metastatic thyroid carcinoma. Six weeks later, he underwent total thyroidectomy and neck dissection. A large thyroid lobe was found with no local invasion and four large Level VI lymph nodes were excised. The pathologic findings confirmed complete excision of a 70 mm widely invasive follicular carcinoma with evidence of vascular invasion and metastasis of three out of the four central neck nodes.

After thyroidectomy, the patient was seen by clinical oncology and radioiodine therapy was administered. He continues to be followed up by the local orthopaedic and ENT teams.

## DISCUSSION

Patients with bone metastases of unknown origin are not uncommon in clinical practice. The primary tumour is most likely found in breast and prostate followed by the thyroid gland [3]. The bone metastases in DTC is osteolytic in nature and its distribution preferentially involves the weight-bearing skeletons such as vertebrae (52.5%), femur (20.4%), pelvis (16.0%) and clavicle (13.6%) [4]. Common manifestations of the osseous metastases include pain, fracture and spinal cord compression associated with lesion in the axial skeleton. In this case, we described an extremely rare scenario where pathological fracture of the upper limb was the initial presentation of metastatic DTC.

Of interest in our case is that the patient presented with a thyroid lump 6 years before which was diagnosed as a dominant nodule with a background of benign MNG. In the absence of suspicious sonographic ultrasound features and benign pathocytological finding of Thy2 on FNAC, the patient was reassured by the general practitioner. Although ultrasound-guided FNAC is an excellent tool for evaluating patients with solitary thyroid nodules, its utility in patients with MNG has been questioned in the past [5]. The British Thyroid Association (BTA) recommends FNAC should be carried out if ultrasound features are equivocal, indeterminate or suspicious of malignancy [6]. In our case, FNAC was performed although the nodule appeared benign and subsequent FNAC result supported the findings that the nodule was benign in nature. Despite this, our patient presented with a malignancy 6 years later. In cases where FNAC were conducted and proven to be benign in patients with non-functional, cervical MNG the incidental thyroid cancer discovered at the time of thyroidectomy can be as high as 23% [5]. Male gender tends to be associated with an increased likelihood of cancer on final pathology [5, 7].

In conclusion, despite the relative rarity of causing pathological fracture in the humerus, thyroid cancer should be

considered during assessment of the patient with pathological fractures of unknown primary origin. Although the gold standard for investigation thyroid nodule remains ultrasound-guided FNAC, a benign FNAC especially in male patients with a MNG may need a more aggressive management due to the increased risk of an undetected thyroid cancer.

### CONFLICT OF INTEREST STATEMENT

None declared.

# **REFERENCES**

- 1. Pittas AG, Adleer M, Fazzari M, Tickoo S, Rosai J, Larson SM, et al. Bone metastases from thyroid carcinoma: clinical characteristics and prognostic variables in one hundred forty-six patients. Thyroid 2000;10:261-8.
- 2. Kallel F, Hamza F, Chargeddine S, Amouri W, Jardak I, Ghorbel A, et al. Clinical features of bone metastasis for differentiated thyroid carcinoma: a study of 21 patients from a Tunisian center. Indian J Endocrinol Metab 2014;18:185-90.
- 3. Rougraff BT. Evaluation of the patient with carcinoma of unknown origin metastatic to bone. Clin Orthop 2003;415:
- 4. Wu K, Hou SM, Huang TS, Yang RS. Thyroid carcinoma with bone metastases: a prognostic factor study. Clin Med Oncol 2008;2:129-34.
- 5. Campbell MJ, Seib CD, Candell L, Gosnell JE, Duh QY, Clark OH, et al. The underestimated risk of cancer in patients with multinodular goiters after a benign fine needle aspiration. World J Surg 2015;39:695-700.
- 6. British Thyroid Association. Guidelines for the management of thyroid cancer. Clin Endocrinol 2014;81:14-5.
- 7. Nixon IJ, Simo R. The neoplastic goitre. Curr Opin Otolaryngol Head Neck Surg 2013;21:143-9.